

Case Report

# Malignant Melanoma – An Exceptional Survival of Five Years

Ashok Kumar Diwan<sup>1\*</sup>, Namita Nangia<sup>2</sup>

<sup>1\*</sup>Associate Professor and Head, <sup>2</sup>Junior Resident, Department of Radiation therapy and Oncology, Government Medical college and Hospital, Nagpur ,Maharashtra, INDIA.

## ABSTRACT

Article History Received: 10 Oct2015 Accepted: 15 Oct2015

\*Correspondence to: Dr.Ashok.k.Diwan Nagpur, INDIA. tinuad76@gmail.com Anorectal melanoma is an uncommon cancer of the anal canal. It is usually misdiagnosed with common benign conditions like haemorrhoids, anal fissure, anal polyp etc. Most patients have distant metastasis at the time of diagnosis. Surgery if feasible is the preffered treatment for both primary and metastatic melanomas. There is no proven role of adjuvant and systemic therapy for metastatic anal melanoma. It is associated with a poor prognosis and overall survival. We report here a case of metastatic anorectal melanoma surviving for more than five years.

**KEYWORDS**: Adjuvant chemotherapy radiotherapy, Inguinal lymph node, Metastatic anorectal melanoma.

#### INTRODUCTION

Melanoma is a neoplasm of the melanocytes which are embryologically derived from the neural crest cells . Anal melanoma is thought to arise from normal melanocytes distal to the dentate line that extend proximally into the rectum<sup>1</sup>. Anal canal is the most common site of GI mucosal melanoma and accounts for less than 1% of all anal malignancies<sup>2</sup>. The incidence rate is reported as 0.4% per million<sup>3</sup>. 0.4%-3.0% of all malignant melanoma are anorectal melanoma<sup>4</sup>. The reported 5-year overall survival rate is 6%-15% after surgery<sup>4</sup>. Casucian females in their sixth-eighth decade are commonly affected<sup>5</sup>. Misdiagnosis as benign conditions early infiltration and distant spread result in poor overall survival. Unlike cutaneous melanoma there are no associated risk factors<sup>6</sup>. Most preferred treatment is surgery if it is feasible. Adjuvant radiotherapy and chemotherapy are used to improve survival<sup>7</sup>. The 5 year survival rate is less than 20%8. We present here a case of mucosal melanoma with metastasis to liver surviving for 5 years after receiving adjuvant chemotherapy and radiotherapy.

#### CASE REPORT

A 65 years old male presented with passage of urine We report here a case of a 42 year old lady who presented to our hospital GMCH Nagpur in November 2010 with complaints of swelling in right inguinal region associated with pain since 4 months. On examination the swelling was 3×2cm with firm to hard consistency. She also gave history of excision of rectal polyp, hemorrhoids in 2009 whose histopathology report was suggestive of spindle cell morphology poorly differentiated carcinoma - Melanoma. She went to TMH hospital for further investigations where IHC was performed and the tumour cells were found to be

positive for S100 and negative for HMB45 Melan A EMA CD34, Desmin favoring melanoma over malignant peripheral nerve sheath tumour. FNAC from the node was positive for deposits of malignant melanoma. She received six cycles of decarbazine vinblastin and cisplatin based chemotherapy from November 2011 to April 2011. After 6 cycles of chemotherapy clinically no inguinal lymph nodes were palpable. Her post 6 cycles chemo CT Abdomen revealed subcentrimetric pelvic lymphadenopathy. She recieved local radiotherapy to pelvic region 40 GY 20 fractions from August 2011 to Sept 2011. Clinical and Radiological examination was normal. She was disease free from 2011-April 2015. In April 2015 she came to OPD with complaints of pain in abdomen. Her contrast enhanced CT scan of abdomen revealed liver metastasis throughout liver parenchyma largest of 7mm×7mm with perirectal and perianal fat stranding and on local examination there was no growth. Decarbazine and Cisplatin based chemotherapy was commenced from May 2015 as she was not affording higher molecule treatment.

#### DISCUSSION

Melanoma is a radio and chemo resistant disease and no systemic therapy is considered standard. Malignant melanoma of anorectal region is the third most common melanoma after skin and ocular.

The most common symptoms are pain and bleeding from per anum, tenesmus, and changes in bowel habits. Common investigations performed are Digital Rectal Examination Proctoscopy Colonoscopy, Biopsy and Contrast Enhanced CT scan of Abdomen to know the extent of the disease. Endoluminal ultrasound is used to determine the tumor thickness nodal status and also helps in delineating lesions amenable to WLE. FNAC from the inguinal lymph nodes is performed to determine the presence of lymph nodal metastasis. Immunohistochemical stains for Melanoma antigens S-100, HMB - 45, and vimentin can also be performed<sup>9</sup>. Epidermoid carcinoma is differentiated from melanoma by polyclonal antiserum carcinoembryonic antigen (CEA) and monoclonal antibodies to CEA<sup>10</sup>.



Fig1: Rectal polypectomy scar in our patient

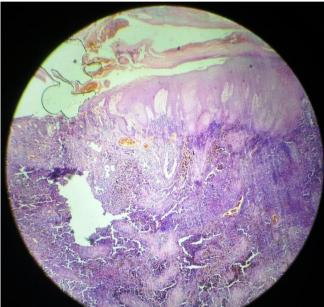

Fig2: 10X section shows stratified squamous epithelial lining. Underlying tissue shows tumour arranged in sheets.

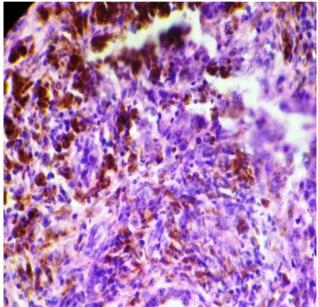

Fig3: 100 Xsection shows the presence of intracytoplasmic brown coloured pigment suggestive of melanoma.

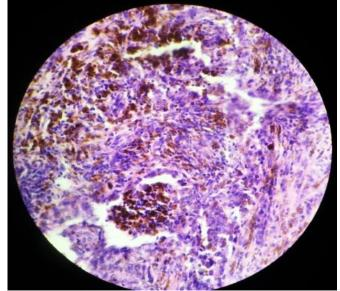

Fig4: 40X, The above figure shows tumour cells having indistinct moderate amount of cytoplasm, oval nuclei with prominent nucleoli with irregular margin.

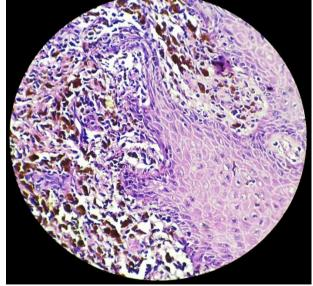

Figure 5: Section from the FNAC of lymph node in 40 x magnification showing tumour cells harboring melanin pigment intracytoplasmically.

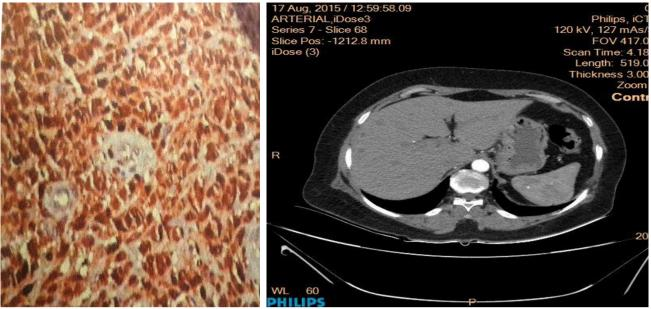

Figure 6: Showing S-100 positivity on Immunohistochemical evaluation.

Figure 7: Contrast enhanced CT scan shows multiple liver metastasis spread throughout the liver parenchyma.

Our subject had presented with past history of pain during defecation and swelling in the inguinal region. She had undergone excision for rectal polyp causing pain per anum. She was evaluated by IHC repeated contrast enhanced CT scan of abdomen regularly at 6monthly intervals. Our subject was incidentally diagnosed with liver metastasis in one of the latest scan as seen in Fig 7.

Surgical excision in the form of APR, WLE and TAE trans anal excision is the definitive treatment. TAE<sup>11</sup> is preferred as it reduces morbidity and chances of local recurrences. It is also recommended to perform sentinel lymph node biopsy alongside TAE<sup>11</sup>. Yeh et Al. reported that there was no significant difference in the local recurrence after APR or TAE<sup>11</sup>. Pessaux et al. recommended APR for large tumours and isolated local recurrences<sup>12</sup>. Wide local excision is undertaken when negative margins can be achieved. WLE favours early recovery and no colostomy in comparison to APR. Thibault and colleagues reviewed 50 cases and observed no difference in survival in patients treated by WLE or APR<sup>13</sup>. Lymph node dissection is preferred for clinically palpable lymph node dissection<sup>14</sup>. Our patient underwent local excision in the form of polypectomy. Figure 1 shows rectal polypectomy scar in our patient. Figure 2, 3 and 4 show the microscopic findings of tumour cells with oval hyperchromatic and pleomorphic nuclei and intracytoplasmic melanin pigment in tumour cells. Figure 5 show the presence of intracytoplasmic melanin pigment in the specimen of inguinal node FNAC and S-100 positivity is seen in figure 6 on Immunohistochemical evaluation.

Decarbazine was earlier used as a single agent and had median response duration of 4-6 months. Combination chemotherapy known as the Dartmouth regimen: Dacarbazine, Cisplatin Carmustine, and Tamoxifen have shown an improved response rate (19%) over dacarbazine alone.  $(10\%)^{15}$ . Side effects like bone marrow suppression, nausea and vomiting are more pronounced with combination chemotherapy<sup>16</sup>.

Biochemotherapy a combination of interferon (IFN), inter leukin-2 and cytotoxic drugs which include cisplatin, vinblastin and decarbazine has been developed. Kim and colleagues at M.D.Anderson observed a median survival of 12 months with biochemotherapy as compared to chemotherapy alone<sup>17</sup>. BRAF and KIT proto oncogene mutation are commonly associated with both cutaneous and anal melanoma. Vermufenib<sup>18</sup> BRAF inhibitor and Ipilimumab19 a monoclonal antibody against CTLA-4 has shown a limited role in metastatic mucosal melanoma. In our case Vinblastin, Cisplatin and Decarbazine combination chemotherapy was administered excellent response was observed and she has been resumed on the same protocol after diagnosis of liver metastasis due to financial constraints.

Role of radiotherapy is limited to post-operative and palliative settings<sup>20</sup>. Bujko and colleagues reported better local control. In preoperative settings no significant benefit has been observed<sup>21</sup>. A study conducted by Ballo et al. in M.D Anderson where radiotherapy was delivered in post-operative settings in a hypofractionated regimen of 30 Gy (5 fractions over 2.5 weeks). The 5-year local control rate was found to be 74%, with a 5-year disease-specific survival of only 36%<sup>22</sup>. Palliative radiotherapy in case of recurrent metastatic and unresectable disease is effective. No difference in survival is found after surgical and radiotherapeutic management<sup>22</sup>. IMRT reduces radiotherapy side effects like skin toxicity, interruptions during treatment, and better local control<sup>23</sup>. Gupta and colleagues recommended that local recurrence after resection can be prevented by interstitial brachytherapy

with cesium137<sup>24</sup>. Lymphedema and procitis are common toxicities when inguinal /pelvic nodes are included in the radiation fields<sup>25</sup>. Radiotherapy to inguinal nodes was planned with a radical and curative intent in our case 100% response rate with survival of more than 5 years was been observed.

Snoj et al. devised electrochemotherpay in an inoperable patient where he increased the permeability of the tissues to chemotherapeutic agent - cisplatin by giving electrical pulses and found significant reduction in the size of the primary after 5 appplications with a total dose of 6mg of cisplatin. The patient was then subjected to surgery which was followed by intracavitatory radiotherapy by Cesium 137 for the primary. However the patient developed inguinal node recurrence after 4 months<sup>26</sup>. Moozar et al. reported that the overall survival after combined modality treatment -surgery radiotherapy and chemotherapy in a Canadian center was 12 months<sup>27</sup>. Our patient received chemotherapy and local radiotherapy to the inguinal nodes and had a good local and systemic control for more than 5 years.

## CONCLUSION

For anorectal malignant melanoma, multimodality treatments including surgery, chemotherapy, and radiotherapy have been used. Surgery is the main treatment. The surgical procedure varies from WLE to APR. Because of nonspecific symptoms, it is easily mistaken for hemorrhoids. Advanced anorectal melanoma most likely represents a systemic disease at time of diagnosis. The prognosis depends on the staging, and it is important to detect anorectal melanoma at an early stage. Therapeutic strategies should be adjusted to the prognosis of the disease. New modalities of medical, biological or immunological therapies have improved the final outcome of these patients.

# **CONFLICTS OF INTEREST**

No authors have any conflicts of interest or financial ties to disclose.

# REFERENCES

1 Morson BC, Volkstadt H. Malignant melanoma of the anal canal. J Clin Pathol. 1963;16:126-32.

2. Roviello F, Cioppa T, Marrelli D, Nastri G, De Stefano A, Hako L, et al. Primary ano-rectal melanoma: considerations on a clinical case and review of the literature. Chir Ital. 2003;55:575-80.

3.Khan M, Bucher N, Elhassan A, Barbaryan A, Ali A.M, Hussain N, Mirrakhimov A.E. Primary Anorectal Melanoma, Department of Internal Medicine, Presence Saint Joseph Hospital, Chicago, Ill., USA Section title: Published: March 2014.

4. Kodai Tomioka, Hitoshi Ojima, Makoto Sohda, Akiko Tanabe, Yasuyuki Fukai, Akihiko Sano, Takahiro Fukuda and Masahiko Murakami. Primary Malignant Melanoma of the Rectum: Report of Two Cases. Case Reports in Surgery Volume 2012, Article ID 247348, 4 pages

5. Coté TR, Sobin LH. Primary melanomas of the esophagus and anorectum: epidemiologic comparison with melanoma of the skin. Melanoma Res 2009;19:58-60.

6. Marc Singer and Matthew G. Mutch. "Anal Melanoma", Journal of Clinical Colon Rectal Surg. ,2006 May; 19(2): 78–87. doi: 10.1055/s-2006-942348.

7. Kelly P, Zagars GK, Cormier JN, Ross MI, Guadagnolo BA: Sphincter-sparing local excision and hypofractionated radiation therapy for anorectal melanoma: a 20-year experience. Cancer 2011;117:4747-4755.

8. Khan M, Bucher N, Elhassan A, Barbaryan A, Ali A.M, Hussain N, Mirrakhimov A.E. Department of Internal Medicine, Presence Saint Joseph Hospital, Chicago, Ill., USA.

9 Ben-Izhak O, Bar-Chana M, Sussman L, Dobiner V, et al. Ki67 antigen and PCNA proliferation markers predict survival in anorectal malignant melanoma. Histopathology. 2002; 41: 519–525.

10 Belli F, Gallino GF, Lo Vullo S, Mariani L, Poiasina E, Leo E. Melanoma of the anorectal region. The experience of the National Cancer Institute of Milano. EJSO. 2009;35:757-62.

11. Greg Turner, Sarah Abbott, Tim Eglinton, Chris Wakeman, Frank Frizelle. Anorectal melanoma: not a haemorrhoid 6th June 2014, Volume 127 Number 1395 12. Pessaux P, Pocard M, Elias D et al. Surgical management of primary anorectal melanoma. Br J Surg. 2004;91:1183-87.

13. Kouros L, Moozar C, Shun Wong and Jean Couture. Anorectal malignant melanoma: treatment with surgery or radiation therapy, or both. Can J Surg. 2003 Oct; 46(5): 345–349.

14.Christos N Stoidis, Basileios G Spyropoulos, Evangelos P Misiakos, Christos K Fountzilas, Panorea P Paraskeva and Constantine I Fotiadis. Diffuse anorectal melanoma; review of the current diagnostic and treatment aspects based on a case report World Journal of Surgical Oncology 2009, 7:64 doi:10.1186/1477-7819-7-64.

15.David Row and Martin R. Weiser. Anorectal Melanoma Clin Colon Rectal Surg. 2009 May; 22(2): 120–126.doi: 10.1055/s-0029-1223844.

16. Chapman P B, Einhorn L H, Meyers M L, et al. Phase III multicenter randomized trial of the Dartmouth regimen versus dacarbazine in patients with metastatic melanoma. J Clin Oncol. 1999;17 (9): 2745–2751. [PubMed]

17. Kim KB, Sanguino AM, Hodges C, Papadopoulos NE, Eton O, Camacho LH, Broemeling LD, Johnson MM, Ballo MT, Ross MI, et al.: Biochemotherapy in patients with metastatic anorectal mucosal melanoma. Cancer 2004, 100:1478-1483.

 Chapman PB, Hauschild A, Robert C, et al. Improved survival with vemurafenib in melanoma with BRAF V600Emutation. NEnglJMed.2011;364: 2507-16.
Postow MA, Luke JJ, Bluth MJ, et al. Ipilimumab for patients with advanced mucosal melanoma. Oncologist. 2013;18

20. Hay A, Liong J, Kumar D, Glees J. A striking response of anorectal melanoma to radiotherapy (locoregional disease confined to perineum and anal canal). Ann R Coll Surg Engl. 2010;92(1):10-12.

21. Bujko K, Nowacki MP, Liszka-Deleck P. Radiation therapy for anorectal melanoma — a report of three cases. Acta Oncol 1998;37:497-9.

22. Ballo M T, Gershenwald J E, Zagars G K et al. Sphincter sparing local excision and adjuvant radiation for anorectal melanoma. J Clin Oncol. 2002;20:4555– 4558. [PubMed]

23. Kachnic LA, Winter K, Myerson RJ, et al. RTOG 0529: a phase 2 evaluation of dose-painted intensity modulated radiation therapy in combination with 5-fluorouracil and mitomycin-C for the reduction of acute morbidity in carcinoma of the anal canal. Int J Radiat Oncol Biol Phys 2013;86:27-33. [PubMed]

24. Gupta R, Sharma SC, Bose SM. Adjuvant interstitial brachytherapy in a case of anorectal melanoma.Trop

Gastroenterol 2000;21:86-7. [PubMed]

25. Kelly P, Zagars GK, Cormier JN, Ross MI, Guadagnolo BA. Sphincter-sparing local excision and hypofractionated radiation therapy for anorectal melanoma: a 20-year experience. Cancer. 2011; 117: 4747–4755. [PubMed]

26. Snoj M, Rudolf Z, Cemazar M, Jancar B, Sersa G. Successful sphincter-saving treatment of anorectal melanoma with electrochemotherapy, local excision, and adjuvant brachyther- apy. Anticancer Drugs 2005;16:345–348

27. Moozar KL, Wong CS, Couture J. Anorectal malignant melanoma: treatment with surgery or radiation therapy, or both. Can J Surg 2003;46:345–349.

**How to cite the article:** Ashok Kumar Diwan, Namita Nangia. Malignant Melanoma –An Exceptional Survival of Five Years. Int J Med Res Prof. 2015, 1(3); 71-75.

**Copyright:** <sup>(i)</sup> the author(s) and publisher IJMRP. This is an open access article distributed under the terms of the Creative Commons Attribution Non-commercial License, which permits unrestricted non-commercial use, distribution, and reproduction in any medium, provided the original work is properly cited.